TrevLyst

Combinated thrombectomy technique
with Trevo and Catalyst

57 years old women

- Total right infarct. NIHSS:16
 - Symptoms onset: 21:00
 - Puncture time: 23:20
-



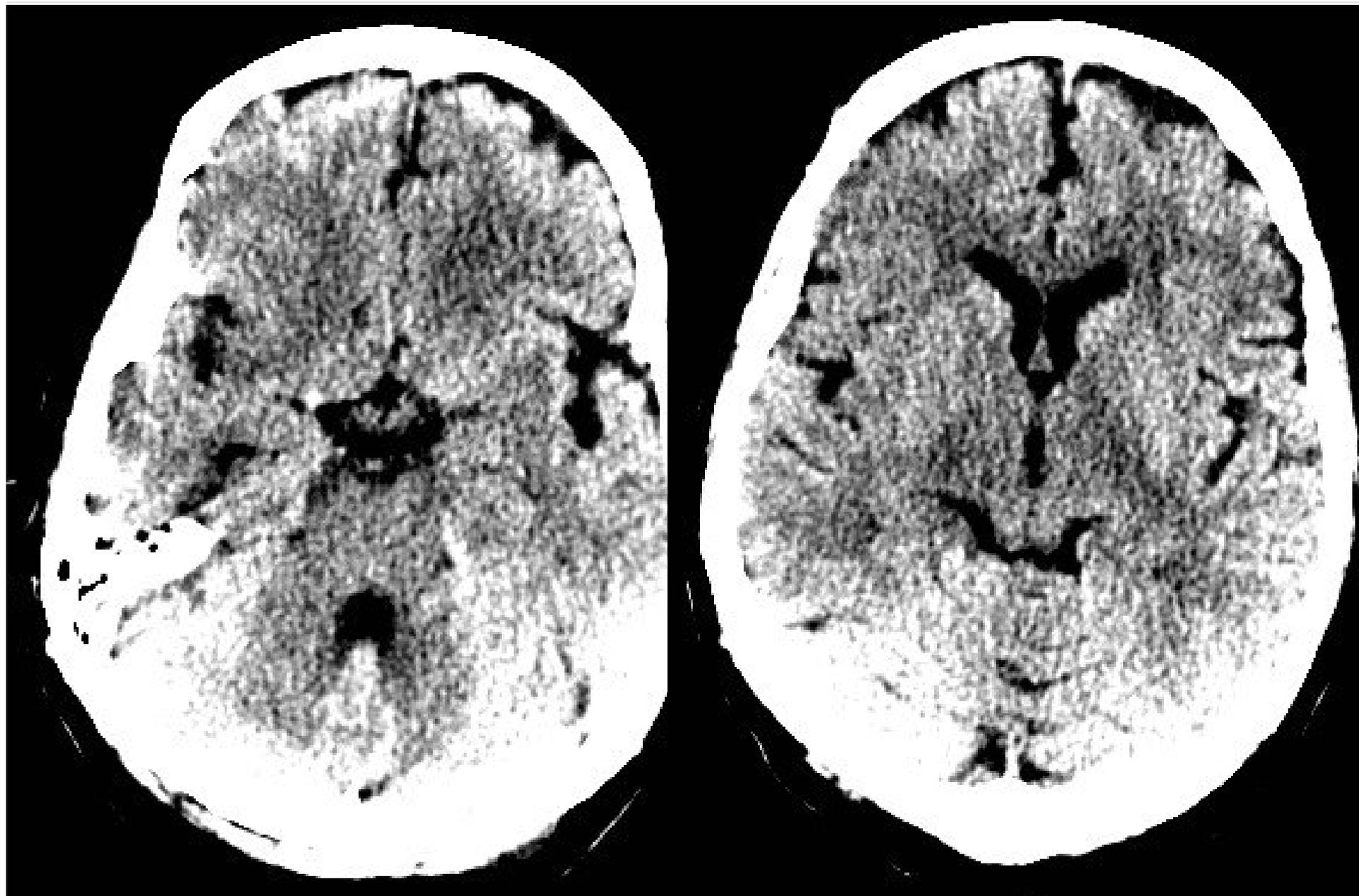

First run: Obstruction of proximal M1.

Rot 0°
Áng 0°
FD 31 cm

Rot -87°
Áng -1°
FD 25 cm

📄 0:00
🕒 5:00
⏮ 0:04:45

📄 0:17
🕒 5:17
⏮ 0:04:45

8
1-9

8
1-9



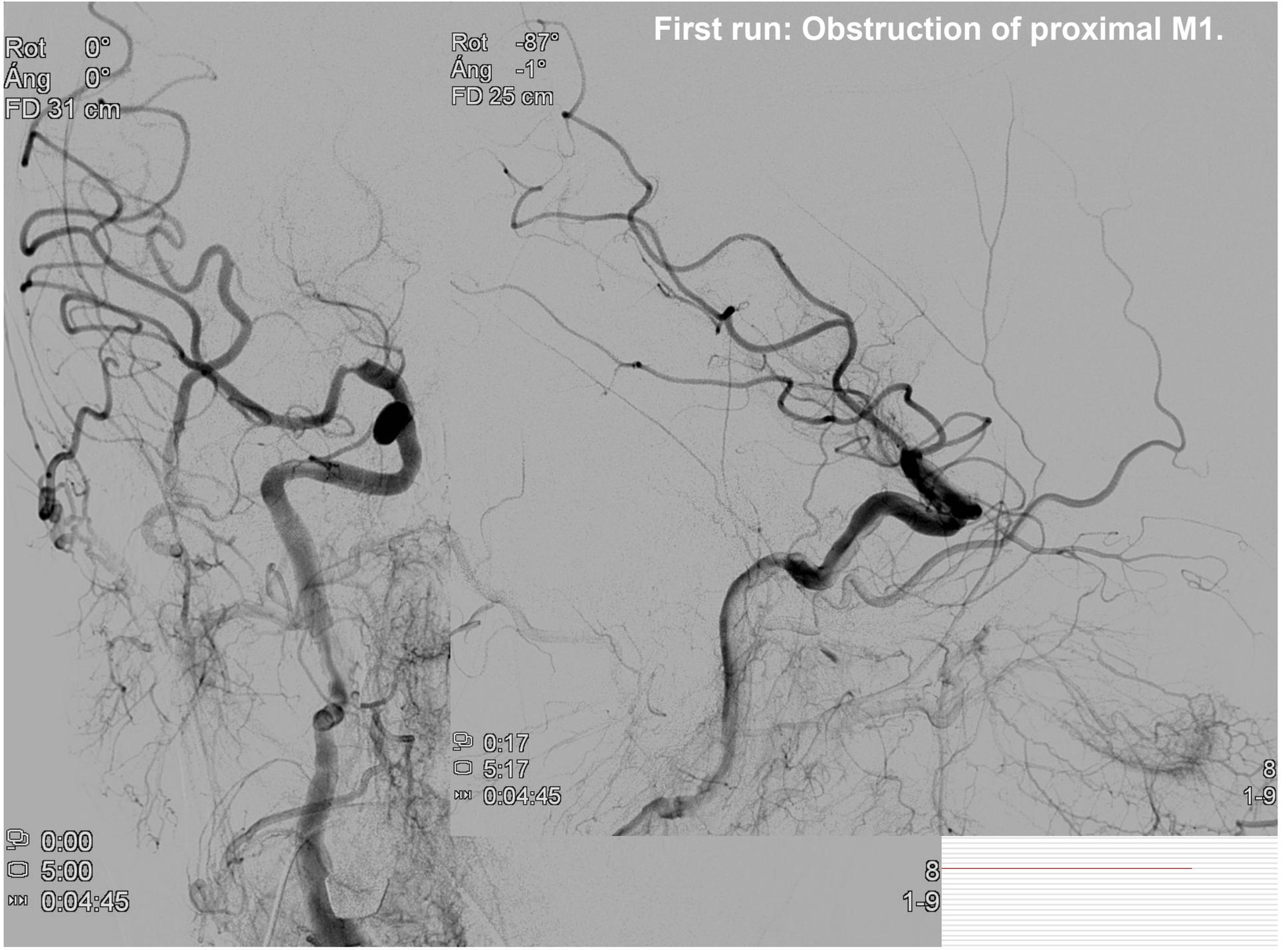

Rot 0°
Áng 0°
FD 31 cm

Rot -87°
Áng -1°
FD 25 cm

1:50
0:08:28

1:67
0:08:28

3

Rot 0°
Ang 0°
FD 31 cm

Rot 0°
Ang 0°
FD 31 cm

Trevo

Catalyst

0:00
0:350
0:11:52

3:50
0:11:52

11
7

11
1-7

Rot 0°
Áng 0°
FD 31 cm

Rot -87°
Áng -1°
FD 25 cm

Last run: Dupplication fo right MCA
Total recanalization with first pass
TICI 2c

📄 0:00
🕒 4:00
⌚ 0:19:16

📄 0:17
🕒 4:17
⌚ 0:19:16

14
1-8

